Raven

Raven is a three year old Malinois who does flyball. Owner had commented her time was slowing down and she was not turning to the right. 6 vets came up with nothing.

Before

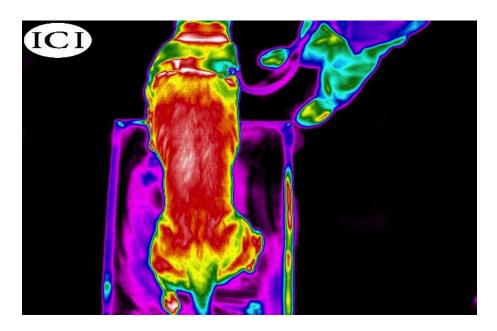

Digatherm Thermal Imaging System easily identified location of soft tissue inflammation.

Treated with Class IV Companion Therapy Laser one time with Deep Tissue Applicator.

One Dose of 2300 Joules over spinal area identified.

After

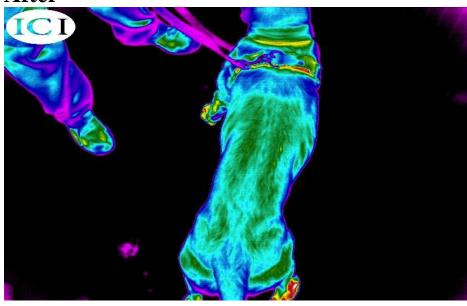

Debbie Gross, DPT, MSPT, Diplomat ABPTS, CCRP Wizard of Paws Physical Rehabilitation for Animals, LLC www.wizardofpaws.net